## **Clinics in Oncology**

9

### Interstitial Lung Disease in Abemaciclib-treated Patients during SARS-CoV-2 Pandemic: A Case Series

Barbolini Monica<sup>1</sup>\*, Omarini Claudia<sup>2</sup>, Toss Angela<sup>3</sup>, Cortesi Giulia<sup>1</sup>, Fiorani Claudia<sup>2</sup>, Piombino Claudia<sup>1</sup>, Dominici Massimo<sup>1</sup> and Piacentini Federico<sup>1</sup>

<sup>1</sup>Department of Medical and Surgical Sciences for Children and Adults, University Hospital of Modena, Italy

<sup>2</sup>Division of Oncology, University Hospital of Modena, Italy

<sup>3</sup>Division of Medical Oncology, University of Modena and Reggio Emilia, Italy

#### Abstract

Abemaciclib is a cyclin-dependent 4/6 inhibitor approved by FDA in 2017 and by EMA in 2018 for treatment of hormone receptors positive, HER2 negative metastatic breast cancer in association with endocrine therapy. In 2019 FDA warned for a rare but severe lung inflammation possibly related to CDK 4/6 inhibitors. At the end of 2019 the world comes to know to a new corona virus causing potential fatal lung injury. Here we report three different cases of interstitial lung disease in patients treated with Abemaciclib during SARS-CoV-2 pandemic at Modena Cancer Center.

Keywords: COVID-19; Metastatic breast cancer; Abemaciclib; Interstitial lung disease

#### Introduction

The Cyclin-Dependent Kinase 4/6 (CDK 4/6) inhibition is the new standard of care in patients with Hormone Receptors positive (HR+), HER2 negative (HER2-) Metastatic Breast Cancer (MBC) [1-6]. In September 2019, FDA warned for a rare but severe lung inflammation that could be related to CDK 4/6 inhibitors (palbociclib, ribociclib and abemaciclib) in patients with MBC. However unspecific, suspicious symptoms can include cough, dyspnea at rest or for low-grade activity, hypoxia and interstitial infiltrates in radiologic exams.

#### **OPEN ACCESS**

#### \*Correspondence:

Monica Barbolini, Department of Medical and Surgical Sciences for Children and Adults, Division of Oncology, University Hospital of Modena, Via del Pozzo 71, 41122 Modena, Italy, E-mail: barbolini.monica@gmail.com Received Date: 08 Nov 2020 Accepted Date: 10 Dec 2020 Published Date: 14 Dec 2020 Citation:

Monica B, Claudia O, Angela T, Giulia C, Claudia F, Claudia P, et al. Interstitial Lung Disease in Abemaciclibtreated Patients during SARS-CoV-2 Pandemic: A Case Series. Clin Oncol. 2020; 5: 1760.

Copyright © 2020 Barbolini Monica. This is an open access article distributed under the Creative Commons Attribution License, which permits unrestricted use, distribution, and reproduction in any medium, provided the original work is properly cited. From December 2019 a new coronavirus causing potential fatal lung injury was isolated and named SARS-CoV-2. The outbreak was identified in Wuhan, China, and since the beginning of 2020 the novel virus spread to the whole world as a pandemic disease. Common symptoms of Coronavirus Disease-19 (COVID-19) are fever, dry-cough, fatigue, dyspnea and it can lead to Acute Distress Respiratory Syndrome (ARDS) and Interstitial Pneumonitis (ILD) [7-9].

# The clinical manifestations as well as case fatality rates have been higher in the elderly, those with comorbidities such as cardio-pulmonary disease or cancer. In a Chinese case series of 138 in-patients, median age was 56 years old, 46.4% of them had preexisting medical conditions such as hypertension (31.2%), diabetes (10.1%) or malignancy (7.2%) [10]. Similar data were found in a greater Italian study by Grasselli et al., that described 1591 patients admitted to Intensive Care Unit (ICU), with at least one comorbidity in 68% of the cases, and in 8% of them it was cancer [11].

Since people with chronic diseases are prone to severe SARS-CoV-2 infection, from the outbreak in Italy at the end of February, the primary concern at the Modena Cancer Center was to protect patients on active oncological treatment. With control measures adopted at our institution (i.e. term scanner at the entrance, face masks for patients and professionals, hand sanitizer), in addition to lockdown arranged by Italian Government, only 9 patients (0.71%), on active anticancer treatment, were diagnosed with SARS-CoV-2 related disease [12].

#### Interstitial lung disease (ILD) during Abemaciclib treatment

The gold standard for SARS-CoV-2 etiological diagnosis is RT-PCR on respiratory tract specimens. People with suspected SARS-CoV-2 infection undergo nasopharyngeal swabs, which is the first test introduced in clinical practice for diagnosis, but it has potential pre-analytical and analytical vulnerabilities (i.e. inadequate collection, handling, storage, contamination, interfering substances). Recently serological assays have become available, but the time needed to develop immune response from infection may represent a limit of these tests [13,14]. Besides SARS-CoV-2 and idiopathic pneumonitis, other potential causes of ILD in MBC patients to keep in mind are: Viral

infections, pneumocystosis, radiation-induced pulmonarytoxicity, lymphangitic carcinomatosis, cardiogenic pulmonary edema, lung involvement of rheumatological diseases and drug-induced pneumonitis (i.e. amiodarone, chemotherapies, immunotherapies and targeted therapies) [15-17]. An accurate diagnosis is crucial for the right management of MBC people with ILD unrelated to SARS-CoV-2, especially when on Abemaciclib or other CDK4/6 inhibitors.

Here, we discuss three suspected cases of ILD diagnosed in patients in treatment with Abemaciclib for MBC during COVID-19 pandemic.

#### **Case Series**

#### Case 1

AV is a 75 years old female diagnosed with lung relapse from hormonal receptor positive - HER2 negative BC, while on adjuvant letrozole. First-line endocrine treatment with Abemaciclib 300 mg daily plus Fulvestrant 500 mg monthly was started in October 2019. No relevant adverse events were recorded. On March 9<sup>th</sup>, 2020 routine restaging CT scan showed bilateral infiltrates of the lung (Figure 1); mild dry cough was the only associated symptom. SARS-CoV-2 swab along with standard bacterial/viral DNA analysis from gargle specimen were performed. The patient was quarantined until RT-PCR negative result. No pathogens in respiratory specimens or relevant blood alterations were identified. Abemaciclib was suspended with resolution of the respiratory symptoms in few weeks without new episodes at the date of the last follow up (July 8<sup>th</sup>, 2020).

#### Case 2

QM is a Chinese 59 years old patient with bone metastases from luminal A-like BC. She was on Abemaciclib 300 mg daily plus Fulvestrant 500 mg monthly since August 9<sup>th</sup>, 2019. Due to anamnestic adult onset still's disease, she is on continuative corticosteroids. On February 21<sup>st</sup>, 2020, a restaging CT scan described interstitial infiltrates in the pulmonary lower left lobe (Figure 2). SARS-CoV-2 swab was negative and no pathogens in respiratory specimens, or relevant blood alterations were identified. Due to the absence of symptoms and the monolateral infiltrates, Abemaciclib was not suspended. No worsening of the radiologic findings nor appearance of clinical symptoms are so far referred.

#### Case 3

MCP was a 62 years old women with bone, liver and lung metastases from Luminal B-like BC. Abemaciclib 300 mg daily plus Fulvestrant

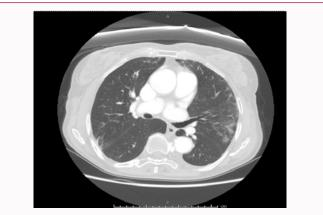

Figure 1: Case 1: Bilateral lung infiltrates found on restaging CT scan in patient with mild symptoms.

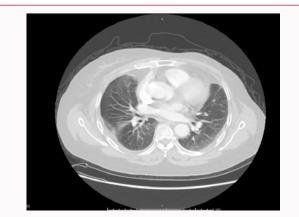

Figure 2: Case 2: Interstitial infiltrates in the pulmonary lower left lobe found on routine CT scan in asymptomatic patient.

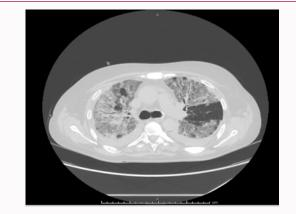

**Figure 3:** Case 3: Diffuse bilateral pulmonary infiltrates found on urgent chest CT scan in patients with severe respiratory symptoms.

500 mg monthly was started on February 14th, 2020. On March 27th she was admitted to emergency room due to cough, dyspnea and fever and was hospitalized as high suspicion of COVID-19. Urgent chest-X-ray showed bilateral interstitial infiltrates. Broad spectrum antibiotics coverage was started. SARS-CoV-2 swabs were performed every two days and resulted negative. Likewise, serology for bacterial, viral and fungal pathogens and repeated blood cultures resulted negative. RT-PCR for bacteria and viruses (SARS-CoV-2 included) on respiratory specimens did not detect any specific pathogen. Clinical conditions progressively worsened and urgent chest CT scan was performed, depicting diffuse bilateral pulmonary infiltrates (Figure 3). PCR remained stable (15 mg/dl) during hospitalization, PCT was repeatedly negative; LDH always remained above upper normal limit. Due to worsening of respiratory parameters despite high flow oxygen therapy and high dose corticosteroids, patient was finally transferred to Intensive Care Unit, but she passed away at the beginning of April.

#### Discussion

In the novel setting of COVID-19 pandemic, differential diagnosis in patients with respiratory symptoms undergoing oncological treatment, is crucial but challenging. ILD is described as a potential adverse event for many oncological drugs, for example immunecheckpoint inhibitors, antibody drugs conjugated, mTor inhibitors and others [18-20]. CDK 4/6 inhibitors are among them. Unlike other oncological drugs, the underlying mechanism of CDK 4/6 related pulmonary toxicity is still unclear, but probably multi factorial. Abemaciclib is a CDK 4/6 inhibitor approved by FDA in 2017 and by EMA in 2018 in association with hormonal therapy for the treatment of HR+/HER2- MBC. In phase III trials the most common adverse events with all CDK 4/6 inhibitors available for clinical practice were diarrhea, nausea, neutropenia, thrombocytopenia and fatigue [3,4]. Recently, FDA warned for a rare but severe lung inflammation that could be related to CDK 4/6 inhibitors.

Here we have reported three cases differently managed at the Modena Cancer Center in the past two months.

Despite potential false negative results at the COVID-19 test on respiratory tract specimens as above discussed, our patients were likely affected by Abemaciclib-induced pneumonitis. In this experience, suspected Abemaciclib-related interstitial pneumonia can manifest with different degrees of gravity, starting from accidental radiological finding to fatal forms of ARDS, independently from the length of therapy. None of the patients was smoker or ex-smoker.

#### Conclusion

CDK 4/6 inhibitors have been shown to improve progression free survival in MBC patients compared to endocrine therapy alone. The overall benefit of these drugs remains greater than the risks, but development of respiratory symptoms and/or radiological findings compatible with diffuse interstitial infiltrates must be considered with caution, since the potential infection with SARS-CoV-2 should be excluded.

A limitation of our case series is that it refers to only three patients in a short period of time; prospective evaluation of specific risk factors for lung inflammation should be pursued, in a wide range of patients, to identify patients who are more likely to develop this potentially lethal adverse event.

#### References

- Turner NC, Ro J, André F, Loi S, Verma S, Iwata H, et al. Palbociclib in hormone-receptor-positive advanced breast cancer. N Engl J Med. 2015;373(3):209-19.
- Slamon DJ, Neven P, Chia S, Fasching PA, De Laurentiis M, Im SA, et al. Phase III randomized study of ribociclib and fulvestrant in hormone receptor-positive, human epidermal growth factor receptor 2-negative advanced breast cancer: MONALEESA-3. J Clin Oncol. 2018;36(24):2465-72.
- Sledge GW Jr, Toi M, Neven P, Sohn J, Inoue K, Pivot X, et al. MONARCH
  Abemaciclib in combination with fulvestrant in women with HR+/ HER2- advanced breast cancer who had progressed while receiving endocrine therapy. J Clin Oncol. 2017;35(25):2875-84.
- Goetz MP, Toi M, Campone M, Sohn J, Paluch-Shimon S, Huober J, et al. MONARCH 3: Abemaciclib as initial therapy for advanced breast cancer. J Clin Oncol. 2017;35(32):3638-46.
- 5. Cristofanilli M, Turner NC, Bondarenko I, Ro J, Im SA, Masuda N, et al. Fulvestrant plus palbociclib versus fulvestrant plus placebo for treatment

of hormone-receptor-positive, HER2-negative metastatic breast cancer that progressed on previous endocrine therapy (PALOMA-3): Final analysis of the multicentre, double-blind, phase 3 randomised controlled trial. Lancet Oncol. 2016;17(4):425-39.

- Sledge GW Jr, Toi M, Neven P, Sohn J, Inoue K, Pivot X, et al. The effect of abemaciclib plus fulvestrant on overall survival in hormone receptorpositive, ERBB2-negative breast cancer that progressed on endocrine therapy-MONARCH 2: A randomized clinical trial. JAMA Oncol. 2019;6(1):116-24.
- Rothan HA, Byrareddy SN. The epidemiology and pathogenesis of Coronavirus Disease (COVID-19) outbreak. J Autoimmun. 2020;109:102433.
- 8. Wu D, Wu T, Liu Q, Yang Z. The SARS-CoV-2 outbreak: What we know. Int J Infect Dis. 2020;94:44-8.
- 9. Zhang X. Epidemiology of COVID-19. N Engl J Med. 2020;382(19):1869.
- Wang D, Hu B, Hu C, Zhu F, Liu X, Zhang J, et al. Clinical characteristics of 138 hospitalized patients with 2019 novel coronavirus-infected pneumonia in Wuhan, China. JAMA. 2020;323(11):1061-9.
- Grasselli G, Zangrillo A, Zanella A, Antonelli M, Cabrini L, Castelli A, et al. Baseline characteristics and outcomes of 1591 patients infected with SARS-CoV-2 admitted to ICUs of the Lombardy region, Italy. JAMA. 2020;323(16):1574-81.
- Omarini C, Maur M, Luppi G, Narni F, Luppi M, Dominici M, et al. Cancer treatment during the coronavirus disease 2019 pandemic: Do not postpone, do it! Eur J Cancer. 2020;133:29-32.
- Lippi G, Simundic AM, Plebani M. Potential preanalytical and analytical vulnerabilities in the laboratory diagnosis of Coronavirus Disease 2019 (COVID-19). Clin Chem Lab Med. 2020;58(7):1070-6.
- 14. Yongchen Z, Shen H, Wang X, Shi X, Li Y, Yan J, et al. Different longitudinal patterns of nucleic acid and serology testing results based on disease severity of COVID-19 patients. Emerg Microbes Infect. 2020;9(1):833-6.
- 15. Oie Y, Saito Y, Kato M, Ito F, Hattori H, Toyama H, et al. Relationship between radiation pneumonitis and organizing pneumonia after radiotherapy for breast cancer. Radiat Oncol. 2013;8:56.
- Klimek M. Pulmonary lymphangitis carcinomatosis: Systematic review and meta-analysis of case reports, 1970-2018. Postgrad Med. 2019;131(5):309-18.
- 17. Fillatre P, Decaux O, Jouneau S, Revest M, Gacouin A, Robert-Gangneux F, et al. Incidence of Pneumocystis jiroveci pneumonia among groups at risk in HIV-negative patients. Am J Med. 2014;127(12):1242.e11-7.
- Omarini C, Thanopoulou E, Johnston SR. Pneumonitis and pulmonary fibrosis associated with breast cancer treatments. Breast Cancer Res Treat. 2014;146(2):245-58.
- 19. Jain A, Shannon VR, Sheshadri A. Immune-related adverse events: Pneumonitis. Adv Exp Med Biol. 2018;995:131-49.
- 20. Willemsen A, Tol J, van Erp NP, Jonker MA, de Boer M, Meek B, et al. Prospective study of drug-induced interstitial lung disease in advanced breast cancer patients receiving everolimus plus exemestane. Target Oncol. 2019;14(4):441-51.