

Submit a Manuscript: http://www.wjgnet.com/esps/ Help Desk: http://www.wjgnet.com/esps/helpdesk.aspx DOI: 10.3748/wjg.v21.i1.360 World J Gastroenterol 2015 January 7; 21(1): 360-368 ISSN 1007-9327 (print) ISSN 2219-2840 (online) © 2015 Baishideng Publishing Group Inc. All rights reserved.

SYSTEMATIC REVIEWS

Giant colonic diverticulum: Clinical presentation, diagnosis and treatment: Systematic review of 166 cases

Giuseppe Nigri, Niccolò Petrucciani, Giulia Giannini, Paolo Aurello, Paolo Magistri, Marcello Gasparrini, Giovanni Ramacciato

Giuseppe Nigri, Niccolò Petrucciani, Giulia Giannini, Paolo Aurello, Paolo Magistri, Marcello Gasparrini, Giovanni Ramacciato, Department of Surgery, Sapienza Università di Roma, St. Andrea Hospital, 00189 Rome, Italy

Author contributions: All authors equally contributed to this paper.

Open-Access: This article is an open-access article which was selected by an in-house editor and fully peer-reviewed by external reviewers. It is distributed in accordance with the Creative Commons Attribution Non Commercial (CC BY-NC 4.0) license, which permits others to distribute, remix, adapt, build upon this work non-commercially, and license their derivative works on different terms, provided the original work is properly cited and the use is non-commercial. See: http://creativecommons.org/ licenses/by-nc/4.0/

Correspondence to: Giuseppe Nigri, MD, PhD, FACS, FRCS, FASCRS, Asistant Professor, Department of Surgery, Sapienza Università di Roma, St. Andrea Hospital, Via di Grottarossa 1037, 00189 Rome, Italy. giuseppe.nigri@uniroma1.it

Telephone: +39-6-33775634 Fax: +39-6-33775634 Received: May 31, 2014 Peer-review started: June 2, 2014 First decision: June 27, 2014 Revised: August 19, 2014 Accepted: September 29, 2014 Article in press: September 30, 2014 Published online: January 7, 2015

Abstract

AIM: To investigate the clinical presentation, diagnosis, and treatment of giant colonic diverticulum (GCD, by means of a complete and updated literature review). GCD is a rare manifestation of diverticular disease of the colon. Less than 200 studies on GCD were published in the literature, predominantly case reports or small patient series.

METHODS: A systematic review of the literature was performed using the Embase and PubMed databases to

identify all the GCD studies. The following MESH search headings were used: "giant colonic diverticulum"; "giant sigmoid diverticulum". The "related articles" function was used to broaden the search, and all of the abstracts, studies, and citations were reviewed by two authors. The following outcomes were of interest: the disease and patient characteristics, study design, indications for surgery, type of operation, and postoperative outcomes. Additionally, a subgroup analysis of cases treated in the last 5 years was performed to show the current trends in the treatment of GCD. A GCD case in an elderly patient treated in our department by a sigmoidectomy with primary anastomosis and a diverting ileostomy is presented as a typical example of the disease.

RESULTS: In total, 166 GCD cases in 138 studies were identified in the literature. The most common clinical presentation was abdominal pain, which occurred in 69% of the cases. Among the physical signs, an abdominal mass was detected in 48% of the cases, whereas 20% of the patients presented with fever and 14% with abdominal tenderness. Diagnosis is based predominantly on abdominal computed tomography. The most frequent treatment was colic resection with en-bloc resection of the diverticulum, performed in 57.2% of cases, whereas Hartmann's procedure was followed in 11.4% of the cases and a diverticulectomy in 10.2%. An analysis of sixteen cases reported in the last 5 years showed that the majority of patients were treated with sigmoidectomy and en-bloc resection of the diverticulum; the postoperative mortality was null, morbidity was very low (1 patient was hospitalized in the intensive care unit for postoperative hypotension), and the patients were discharged 4-14 d after surgery.

CONCLUSION: Giant colonic diverticulum is a rare manifestation of diverticular diseases. Surgical treatment, consisting predominantly of colonic resection with *en bloc* resection of the diverticulum, is



the preferred option for GCD and guarantees excellent results.

Key words: Giant; Colonic; Diverticulum; Sigmoid; Surgery

© The Author(s) 2015. Published by Baishideng Publishing Group Inc. All rights reserved.

Core tip: This article presents a systematic and comprehensive review of all the studies concerning giant colonic diverticulum. The majority of the published studies are case reports on single cases. The authors performed an extensive literature search and a systematic review, with the aim of collecting and providing complete and updated information regarding the clinical presentation, diagnosis, and treatment of this rare disease. The results of the review indicate that surgical treatment, consisting predominantly of colonic resection with *en bloc* resection of the diverticulum, is the preferred option for giant colonic diverticulum and guarantees excellent results.

Nigri G, Petrucciani N, Giannini G, Aurello P, Magistri P, Gasparrini M, Ramacciato G. Giant colonic diverticulum: Clinical presentation, diagnosis and treatment: Systematic review of 166 cases. *World J Gastroenterol* 2015; 21(1): 360-368 Available from: URL: http://www.wjgnet.com/1007-9327/full/v21/i1/360.htm DOI: http://dx.doi.org/10.3748/wjg.v21.i1.360

INTRODUCTION

Giant colonic diverticulum (GCD) is a rare manifestation of diverticular disease of the colon^[1]. Fewer than 200 studies, predominantly case reports or small patient series, have been published^[2]. In this study, we present a comprehensive and updated review of the literature and a GCD case in an elderly patient. We identified 166 GCD cases published in the literature, to extract and discuss the complete and updated information on the diagnosis and treatment of GCD.

We hypothesize that an updated and complete review is needed to clarify and summarize current knowledge on this subject. The information is fragmented and available only from case reports or small series, and the published systematic reviews are not recent. Changes in the diagnosis and treatment of GCD have occurred in recent years such as the widespread use of computed tomography for the diagnosis of GCD and the diminution of the use of barium enemas as well as the emerging role of laparoscopic surgery with the first cases treated by laparoscopic sigmoidectomy; these changes should be emphasized. We hypothesize that a comprehensive review might provide useful, relevant and updated information to help clinicians in the diagnosis and treatment of this rare disease. In this review, a subgroup analysis of the previous five years was conducted to analyze the current trends and

emerging possibilities in the treatment of this disease.

MATERIALS AND METHODS

Internal Review Board authorized this study

Systematic review of the literature: A systematic literature search of the literature was performed using the Embase and PubMed databases to identify all the published studies on GCD. The following MESH search headings were used: "giant colonic diverticulum"; "giant sigmoid diverticulum". The "related articles" function was used to broaden the search, and all the abstracts, studies, and citations were reviewed. The studies on pediatric patients were excluded.

Two reviewers independently extracted the following information from each study using standardized extraction tables developed a priori: the first author, year of publication, characteristics of the disease and patients, study design, indications for surgery, type of operation, and post-operative outcomes.

Additionally, a subgroup analysis of the cases treated in the previous 5 years was performed to show the current trends in the treatment of GCD.

Case presentation

A case of GCD in an elderly patient treated in our department by a sigmoidectomy with primary anastomosis and a diverting ileostomy is presented as a typical example of the disease.

RESULTS

One hundred and thirty-eight studies were identified^[1-138], including 166 patients. The results of the systematic review are reported in Tables 1, 2, 3 and 4.

Clinical presentation

Regarding the clinical presentation, abdominal pain was the most common symptom (69% of the cases), followed by constipation (17%), sensation of an abdominal mass (17%), vomiting (12%), and diarrhea (11%). Rectal bleeding was present in 9% of the patients. Among the physical signs, an abdominal mass was detected in 48% of the cases, whereas 20% of the patients presented with fever and 14% with abdominal tenderness. Perforation was diagnosed at presentation or at the time of surgery in 44/166 patients (26.5%).

Diagnosis

A computed tomography (CT) scan is the most accurate and recommended examination and permits a correct diagnosis in nearly all the cases. In the first cases, a barium enema was used. A colonoscopy is generally avoided because of the risk of perforation.

Treatment of GCD

A colic resection with an en-bloc resection of the diverticulum was the most frequent treatment, performed



WJG | www.wjgnet.com

Table 1 Symptoms of giant colonic diverticulum in 166 patients (review of the literature) n (%)

Symptoms Patients ($n = 160$				
Abdominal pain	115 (69)			
Constipation	29 (17)			
Diarrehea	19 (11)			
Vomiting	20 (12)			
Nausea	16 (10)			
Abdominal mass	29 (17)			
Rectal bleeding/melena	15 (9)			
Urinary problems	11 (7)			
Weight loss	8 (5)			
Asymptomatic	7 (4)			
Anorexia	7 (4)			
Vaginal bleeding	2 (1)			
Meteorism	3 (2)			
Dyspepsia	1 (0.6)			
Symptoms of bowel obstruction	2 (1)			
Difficulty in breathing	1 (0.6)			
Tenesmus	1 (0.6)			

Each patient may present with one or more symptoms.

Table 2 Signs of giant colonic diverticulum in 166 patients (review of the literature) n (%)

Physicalsigns	Patients $(n = 166)$		
Abdominal mass, non-tender	47 (28)		
Abdominal mass, tender	34 (20)		
Fever	33 (20)		
Abdominal tenderness	24 (14)		
Normal	15 (9)		
Acute abdomen	10 (6)		
Abdominal distension	15 (9)		

One or more signs may be present in each patient.

in 57.2% of the cases. Hartmann's procedure was used in 11.4% of the cases, and a diverticulectomy was performed in 10.2% of the cases. In emergency settings, Hartmann's resection might be performed; its disadvantage is the need of a second complex surgical procedure to restore the intestinal continuity. The treatments used in the remnant cases are reported in Table 3.

A sub-group analysis of 16 patients treated in the previous five years (Table 4) showed that only one patient was treated with a simple diverticulum resection. In this case, the GCD did not communicate with the bowel lumen^[15]; no information is reported regarding the postoperative course in this case. A laparoscopic collectomy has been reported to be safe^[1], however, it was performed only in 4 patients and only in the previous 5 years. In the previous five years, no postoperative mortality was reported, and complications occurred only in 1 patient (postoperative hypotension requiring 24-h hospitalization in the intensive care unit), and the duration of hospital stay ranged from 4 to 14 d^[417]. Only one case of recurrent GCD is reported in the literature, which occurred after a diverticulectomy^[45]. No recurrences are reported after a colectomy and *en bloc* diverticulectomy.

Non-surgical treatments have been rarely used and are

Table 3 Treatment of giant colonic diverticulum in 166 patients (review of the literature) n (%)

Operation	Patients $(n = 166)$	
Resection, primary anastomosis	95 (57.2)	
Resection, primary anastomosis and drainage	1 (0.6)	
Diverticulectomy	17 (10.2)	
Resection, colostomy	19 (11.4)	
Conservative treatment	13 (7.8)	
Diverticulectomy,colostomy	3 (1.8)	
Drainage	4 (2.4)	
Not mentioned	4 (2.4)	
Laparoscopic colectomy	5 (3)	
Excision of the cyst	3 (1.8)	
Colectomy, ileostomy	1 (0.6)	
computed tomography-guided percutaneous	1 (0.6)	
intervention		

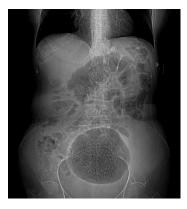

Figure 1 Abdominal X-ray shows a large gas-filled cavity in the lower abdomen.

considered in patients refusing surgery and in high-risk patients to resolve acute inflammation and are typically followed by a delayed elective segmental colectomy.

Case presentation: An 80-year-old woman was admitted to the surgery department with a 2-d history of rectal bleeding, associated with left lower quadrant abdominal pain, abdominal swelling and nausea. The patient had reported episodic abdominal pain for 10-12 mo prior to admission. She did not report any changes in bowel habits. Her prior medical history included hypertension treated with beta-blockers. Previous surgeries included a hysterectomy 30 years before and an appendectomy in her childhood. The patient's weight was 60 kg, and her height was 160 cm, with a BMI of 23.44.

On clinical examination the abdomen was distended, soft, and mildly tender on the lower abdominal quadrants, where a large mass was palpable. The blood tests revealed a hemoglobin level of 7.7 g/dL, a white blood cell count of 11.42×10^3 /uL and neutrophil level of 79.9%. The C-reactive protein level was 9.94 mg/dL. An abdominal X-ray showed a large gas-filled cavity in the lower abdomen (Figure 1). An axial noncontrast CT scan showed a 15.5 cm x 10.5 cm cystic lesion containing air and fluid, with a thick wall (Figure 2). A large cyst, adherent to the antimesenteric border



WJG | www.wjgnet.com

Ref.	Treatment	Туре	Complications	Hospital stay
Kam et al ^[4]	Left colectomy with primary anastomosis and abscess drainage	1,2	No	NR
Kim et al ^[5]	Laparoscopic right colectomy	3	No	7 d
Filippucci et al ^[6]	Sigmoid resection with primary anastomosis	NR	No	NR
Mahamid et al ^[7]	Laparoscopic sigmoidectomy	NR	Nr	NR
Khaikin et al ^[8]	Hartmann's resection	2	No	NR
Anderton et al ^[9]	IV antibiotics (high-risk for laparotomy)	NR	No	3 d
Olakowski et al ^[10]	Right colectomy	3	No	7 d
Sasi et al ^[11]	Hartmann's resection	NR	No	NR
Beddy et al ^[12]	Hartmann's resection	2	Hypotension	14 d
Collin et al ^[13]	Laparoscopic sigmoidectomy	2	No	4 d
Hogan et al ^[14]	No treatment (asymptomatic patient)	NR	Nr	NR
Chatora et al ^[15]	Excision of the cyst	1	No	NR
	laparoscopic sigmoidectomy	1	No	NR
Abdelrazeq et al ^[16]	Sigmoidectomy	NR	No	NR
Guarnieri et al ^[17]	Left colectomy	NR	No	9 d
Present study	Sigmoid resection with primary anastomosis and ileostomy	2	No	7 d

Table 4 Case reports of giant colonic diverticulum in adults, published in the last 5 years

NR: Not reported.

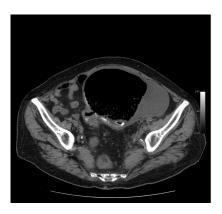

Figure 2 Axial non-contrast computed tomography scan shows a 15.5 cm x 10.5 cm cystic lesion containing air and fluid, with a thick wall.

of the sigmoid colon, was found during a laparotomy. Resection of the cyst en-bloc with the sigmoid colon, primary colonic anastomosis and loop ileostomy were performed. The postoperative course was uneventful and the patient was discharged on post-operative day 7. The pathology examination showed a giant colonic diverticulum containing blood and feces, with acute and chronic inflammation and foreign-body giant-cells, with no evidence of malignancy. The GCD was classified as type 2 according to McNutt *et al*^[3].

DISCUSSION

Definition and prevalence

Giant colonic diverticula are colic diverticula greater than 4 cm in size, by definition; approximately 90% of the cases involve the sigmoid colon^[2]. They might be isolated, but in 85% of the cases, GCDs are associated with concomitant diverticular disease^[19].

Pathogenesis

Different hypotheses might explain the development

of GCD. One theory asserts that it is caused by a unidirectional ball-valve mechanism through a tiny communicating diverticular neck, which causes air entrapment and gradual enlargement of the diverticulum^[20]. Another hypothesis is that GCD is secondary to the action of gas forming organisms^[21].

Classification

McNutt *et al*^[3] classified GCD in three types. Type 1 diverticula (22% of the cases, according to Steenvoorde *et al*^[2]) are pulsion diverticula, which enlarge gradually (pseudo-diverticula such as small colonic diverticula), with remnants of muscularis mucosa and true muscularis, which ends at the colonic border of the diverticulum. Chronic inflammatory cells and granulation and fibrous tissue are present in its wall. Type 2 diverticula (inflammatory diverticula, 66% of the cases^[2]) are secondary to a subserosal perforation, leading to a walled off abscess cavity communicating with the bowel lumen and gradually enlarging. Their wall is composed of fibrous scar tissue, without a normal intestinal layer.

Type 3 (true diverticula, 12% of the cases^[2]) contains all the bowel layers with a well-developed smooth muscle wall and is in continuity with the gut lumen. Type 3 diverticula most likely have a congenital origin. The etiology of the true giant diverticulum is possibly related to anomalous embryologic development and is sometimes referred to as a congenital diverticulum.

Clinical presentation

The clinical presentation is variable, ranging from an acute presentation with severe complications to no symptoms. An acute presentation (30%-35% of the patients) is characterized by an acute onset of abdominal pain, eventually associated with fever, nausea, vomiting, and rectal bleeding^[1,22,23]. In two thirds of the patients, a palpable mass is noticed at the physical examination^[22]. Complications occur in 15%-35% of the cases^[24]. The

most common complication is peritonitis, caused by the perforation of the GCD, followed by abscess formation, intestinal obstruction, volvulus, and infarction^[22]. Rarely, a carcinoma might develop from the diverticular mucosa^[25]. Chronic presentation (30%-35% of the patients) is characterized by intermittent abdominal discomfort, bloating, and constipation, which might be associated with a palpable and soft abdominal mass, with variations in size^[22]. Approximately 10% of the patients are asymptomatic; the mass is typically detected on examination or from radiological or endoscopic exams.

As shown in Tables 1 and 2, our review of 166 patients^[1-138] showed that abdominal pain was the most common symptom (69% of cases), followed by constipation (17%), and a sensation of an abdominal mass (17%). Among the physical signs, an abdominal mass was detected in 48% of the cases, whereas 20% of the patients presented with fever.

Diagnosis

An abdominal X-ray typically shows a large gas-filled cyst (Ballon sign), with an air-fluid level and regular and smooth walls^[26]. A CT scan is the most accurate exam, and it permits a correct diagnosis in nearly all the cases, demonstrating a smooth-walled gas-containing structure^[27]. Barium enemas might show communication between the bowel lumen and the GCD in 60%-70% of the cases; a rare complication of an enema is a GCD perforation requiring emergency surgical treatment. A colonoscopy is rarely performed because it might cause GCD perforation^[28].

Treatment

The preferred treatment of uncomplicated GCD is resection of the diverticulum and adjacent colon with primary colonic anastomosis $^{\left[4\right] },$ with or without a temporary diverting ileostomy. A simple diverticulectomy has been rarely reported^[29] and should be avoided in case of concomitant diverticular disease. When a diverticulectomy and colonic suture are performed, there is a consistent risk of dehiscence because the diverticular neck is frequently wide and the surrounding tissue is inflammatory. The analysis of the literature showed that colic resection with an e-bloc resection of the diverticulum was the most frequent treatment and was performed in 57.2% of the cases. Hartmann's procedure was used in 11.4% of the cases, and a diverticulectomy was performed in 10.2% of the cases. In emergency settings, Hartmann's resection might be performed; its disadvantage is the need of a second complex surgical procedure to restore the intestinal continuity. The treatment of the remaining cases is reported in Table 3.

A sub-group analysis of the previous 5 years (Table 4) showed that in that time period only one patient was treated with a simple diverticulum resection. In this case, the GCD did not communicate with the bowel lumen^[15]; no information is reported regarding the postoperative course. A laparoscopic colectomy has been reported to be

safe^[7], but it was performed only in 4 patients and only in the previous 5 years, most likely because most authors felt that open surgery is safer in this setting, in consideration of the large size of the GCD and the risk of diverticular perforation and fecal peritoneal contamination. Surgical treatment guarantees excellent results. In the previous five years, no postoperative mortality was reported, complications occurred only in 1 patient (postoperative hypotension requiring a 24-h hospitalization in the intensive care unit), and the hospital stay ranged from 4 to 14 d^[4-17]. No recurrences are reported after colectomy and *en bloc* diverticulectomy.

Non-surgical treatments have been rarely used, and include percutaneous drainage^[1], stent placement in the diverticular neck with drainage in the colic lumen^[19], and antibiotics^[9]. These options are considered in patients refusing surgery, and in high-risk patients, to resolve GCS acute inflammation, and are typically followed by delayed elective segmental colectomy.

GCD is a rare but potentially dangerous pathological entity. A correct diagnosis is predominantly based on an abdominal CT scan. A segmental colectomy with en-bloc diverticular resection and primary anastomosis with or without a diverting ileostomy is the preferred and most frequent treatment, and it is indicated in asymptomatic patients as well, to prevent potential dangerous complications (primarily, peritonitis from diverticular perforation). In emergency settings or in high-risk patients, Hartmann's procedure might be performed. Laparoscopic surgery has been reported to be safe; however, it has been performed only in 4 patients in the previous five years. Surgical treatment guarantees excellent results. In the previous 5 years, the mortality was null, morbidity very low (1 patient was hospitalized in the intensive care unit for postoperative hypotension), and the patients were discharged 4-14 d after surgery.

COMMENTS

Background

Giant colonic diverticulum (GCD) is a rare manifestation of diverticular disease of the colon. In the literature, fewer than 200 studies were published, predominantly case reports or small patient series. In this study, we present a comprehensive and updated systematic review of the literature and a case of GCD in an elderly patient.

Research frontiers

The pathogenesis and best treatment options of GCD are important areas of research on the subject.

Innovations and breakthroughs

This article provides a complete systematic review of the literature on GCD, summarizing the current evidence on the clinical presentation, diagnosis, and treatment options of this rare disease. Additionally, an example case is presented.

Applications

To guide the clinical management of patients presenting with GCD.

Terminology

Giant colonic diverticula are colic diverticula greater than 4 cm in size, by definition; approximately 90% of the cases involve the sigmoid colon. They might be isolated, however, in 85% of the cases, GCDs are associated with concomitant diverticular disease.

Peer review

This manuscript describes a case of an 80-year-old lady presenting with rectal bleeding in whom a giant diverticulum of the sigmoid colon was diagnosed and surgically treated. Also a review of this rare variant of colonic diverticular disease is reported. It is a useful overview of this pathological condition, its clinical manifestations and treatment options.

REFERENCES

- Praveen BV, Suraparaju L, Jaunoo SS, Tang T, Walsh SR, Ogunbiyi OA. Giant colonic diverticulum: an unusual abdominal lump. J Surg Educ 2007; 64: 97-100 [PMID: 17462210 DOI: 10.1016/j.jsurg.2006.10.007]
- 2 Steenvoorde P, Vogelaar FJ, Oskam J, Tollenaar RA. Giant colonic diverticula. Review of diagnostic and therapeutic options. *Dig Surg* 2004; 21: 1-6; discussion 6 [PMID: 14631129 DOI: 10.1159/000074833]
- 3 **McNutt R**, Schmitt D, Schulte W. Giant colonic diverticulathree distinct entities. Report of a case. *Dis Colon Rectum* 1988; **31**: 624-628 [PMID: 3402287 DOI: 10.1007/BF02556799]
- Kam JC, Doraiswamy V, Spira RS. A rare case presentation of a perforated giant sigmoid diverticulum. *Case Rep Med* 2013; 2013: 957152 [PMID: 24288544 DOI: 10.1155/2013/957152]
- 5 Kim HJ, Kim JH, Moon OI, Kim KJ. Giant ascending colonic diverticulum presenting with intussusception. *Ann Coloproctol* 2013; 29: 209-212 [PMID: 24278860 DOI: 10.3393/ ac.2013.29.5.209]
- 6 Filippucci E, Pugliese L, Pagliuca V, Crusco F, Pugliese F. Giant sigmoid diverticulum: a rare cause of common gastrointestinal symptoms. *Intern Emerg Med* 2012; 7 Suppl 2: S149-S151 [PMID: 22411617 DOI: 10.1007/s11739-012-0769-x]
- 7 Mahamid A, Ashkenazi I, Sakran N, Zeina AR. Giant colon diverticulum: rare manifestation of a common disease. *Isr Med Assoc J* 2012; 14: 331-332 [PMID: 22799070]
- 8 Khaikin M, Zbar AP, Mezhibovsky V, Gutman M, Weidenfeld J, Aviel-Ronen S. Perforated giant sigmoid diverticulum. *Tech Coloproctol* 2013; **17**: 251-252 [PMID: 22080183 DOI: 10.1007/s10151-011-0788-z]
- 9 Anderton M, Griffiths B, Ferguson G. Giant sigmoid diverticulitis mimicking acute appendicitis. Ann R Coll Surg Engl 2011; 93: e89-e90 [PMID: 21929895 DOI: 10.1308/147870 811X591008]
- 10 Olakowski M, Jabłońska B, Lekstan A, Szczęsny-Karczewska W, Pilch-Kowalczyk J, Kohut M. Gastrointestinal image: a true giant transverse colon diverticulum. *J Gastrointest Surg* 2011; **15**: 1289-1291 [PMID: 21404077 DOI: 10.1007/s11605-011-1462-5]
- 11 Sasi W, Hamad I, Quinn A, Nasr AR. Giant sigmoid diverticulum with coexisting metastatic rectal carcinoma: a case report. J Med Case Rep 2010; 4: 324 [PMID: 20955549 DOI: 10.1186/1752-1947-4-324]
- 12 Beddy D, DeBlacam C, Mehigan B. An unusual cause of an acute abdomen--a giant colonic diverticulum. J Gastrointest Surg 2010; 14: 2016-2017 [PMID: 20509001 DOI: 10.1007/ s11605-010-1235-6]
- 13 Collin JE, Atwal GS, Dunn WK, Acheson AG. Laparoscopicassisted resection of a giant colonic diverticulum: a case report. J Med Case Rep 2009; 3: 7075 [PMID: 19830136 DOI: 10.1186/1752-1947-3-7075]
- 14 Hogan RB, Phillips P, Boyd SA, Williams JC. Two-year retention of Bravo capsule in a giant colonic diverticulum. *Am J Gastroenterol* 2009; **104**: 1062 [PMID: 19277022 DOI: 10.1038/ajg.2008.176]
- 15 Chatora GT, Kumaran M. Giant colonic pseudo-diverticula importance of, and aids to radiological diagnosis: a case series. *Cases J* 2009; 2: 9314 [PMID: 20062637 DOI: 10.1186/17 57-1626-2-9314]
- 16 **Abdelrazeq AS**, Owais AE, Aldoori MI, Botterill ID. A giant colonic diverticulum presenting as a 'phantom mass': a case

report. J Med Case Rep 2009; 3: 29 [PMID: 19173728 DOI: 10.1186/1752-1947-3-29]

- 17 Guarnieri A, Cesaretti M, Tirone A, Francioli N, Piccolomini A, Vuolo G, Verre L, Savelli V, Di Cosmo L, Carli AF. Giant Sigmoid Diverticulum: A Rare Presentation of a Common Pathology. *Case Rep Gastroenterol* 2009; **3**: 5-9 [PMID: 20651957 DOI: 10.1159/000200014]
- 18 Zeina AR, Nachtigal A, Matter I, Benjaminov O, Abu-Gazala M, Mahamid A, Kessel B, Amitai M. Giant colon diverticulum: clinical and imaging findings in 17 patients with emphasis on CT criteria. *Clin Imaging* 2013; 37: 704-710 [PMID: 23312457 DOI: 10.1016/j.clinimag.2012.11.004]
- 19 Singh AK, Raman S, Brooks C, Philips D, Desai R, Kandarpa K. Giant colonic diverticulum: percutaneous computed tomography-guided treatment. *J Comput Assist Tomogr* 2008; 32: 204-206 [PMID: 18379302 DOI: 10.1097/ RCT.0b013e3180683bd8]
- 20 Toiber-Levy M, Golffier-Rosete C, Martínez-Munive A, Baquera J, Stoppen ME, D'Hyver C, Quijano-Orvañanos F. Giant sigmoid diverticulum: case report and review of the literature. *Gastroenterol Clin Biol* 2008; **32**: 581-584 [PMID: 18353583 DOI: 10.1016/j.gcb.2008.01.020]
- 21 Salazar-Ibargüen J, Escárcega RO, Pérez Chávez G. Giant sigmoid colon diverticulum. *Dig Surg* 2007; 24: 17-18 [PMID: 17369676 DOI: 10.1159/000100913]
- 22 de Oliveira NC, Welch JP. Giant diverticula of the colon: a clinical assessment. Am J Gastroenterol 1997; 92: 1092-1096 [PMID: 9219776]
- 23 Choong CK, Frizelle FA. Giant colonic diverticulum: report of four cases and review of the literature. *Dis Colon Rectum* 1998; **41**: 1178-1185; discussion 1185-1186 [PMID: 9749503 DOI: 10.1007/BF02239441]
- 24 Majeski J, Durst G. Obstructing giant colonic diverticulum. South Med J 2000; 93: 797-799 [PMID: 10963512 DOI: 10.1097/ 00007611-200093080-00011]
- 25 Abou-Nukta F, Bakhos C, Ikekpeazu N, Ciardiello K. Ruptured giant colonic diverticulum. *Am Surg* 2005; 71: 1073-1074 [PMID: 16447484]
- 26 Thomas S, Peel RL, Evans LE, Haarer KA. Best cases from the AFIP: Giant colonic diverticulum. *Radiographics* 2006; 26: 1869-1872 [PMID: 17102056 DOI: 10.1148/rg.266065019]
- 27 Sassani P, Singh HM, Gerety D, Abbas MA. Giant colonic diverticulum: endoscopic, imaging, and histopathologic findings. *Perm J* 2008; 12: 47-49 [PMID: 21369512]
- 28 Paoluzi OA, Tosti C, Andrei F, Stroppa I, Pallone F. Look out before polypectomy in patients with diverticular disease--a case of a large, inverted diverticulum of the colon resembling a pedunculated polyp. *Can J Gastroenterol* 2010; 24: 61-63 [PMID: 20186359]
- 29 Gendy RK, Jeffery PJ. Giant diverticulum of colon treated by diverticulectomy. *Hosp Med* 2000; 61: 362 [PMID: 10953748 DOI: 10.12968/hosp.2000.61.5.1340]
- 30 Mohammad AI, Ben-Nakhi AM, Khoursheed M. Giant sigmoid diverticulum: a case report. *Med Princ Pract* 2009; 18: 70-72 [PMID: 19060496 DOI: 10.1159/000163052]
- 31 Shetty K, Selvam LA. Electronic clinical challenges and images in GI: image 2. Giant sigmoid diverticular abscess. *Gastroenterology* 2008; 135: e3-e4 [PMID: 18694753 DOI: 10.1053/j.gastro.2008.07.051]
- 32 Scott DA, Glancy S. Spontaneous resolution of a giant colonic diverticulum. *Clin Radiol* 2008; 63: 833-835 [PMID: 18555044 DOI: 10.1016/j.crad.2007.08.018]
- 33 McQuade KL, Foreman ML. Giant colonic diverticulum. *Proc* (Bayl Univ Med Cent) 2008; 21: 25-26 [PMID: 18209750]
- 34 Hurreiz H, Mayes R, Humphreys G. A giant sigmoid diverticulum presenting as an upper abdominal mass. *Ir J Med Sci* 2008; 177: 409-411 [PMID: 17909880 DOI: 10.1007/ s11845-007-0090-2]
- 35 **Yoon SE**, Lee YH, Yoon KH, Kim EA, Choi SS, Juhng SK, Yun KJ, Park WC. Complicated giant diverticulum of the

transverse colon accompanied by right inguinal hernia of the greater omentum. *Br J Radiol* 2007; **80**: e201-e204 [PMID: 17928488 DOI: 10.1259/bjr/23274345]

- 36 Al-Jaroof AH, Al-Zayer F, Meshikhes AW. A case of sigmoid colon duplication in an adult woman. *BMJ Case Rep* 2014; 2014: bcr2014203874 [PMID: 25096653 DOI: 10.1136/ bcr-2014-203874]
- 37 Chaiyasate K, Yavuzer R, Mittal V. Giant sigmoid diverticulum. Surgery 2006; 139: 276-277 [PMID: 16455339 DOI: 10.1016/j.surg.2005.05.023]
- 38 Altaf N, Geary S, Ahmed I. Giant colonic diverticulum. J R Soc Med 2005; 98: 169-170 [PMID: 15805562 DOI: 10.1258/ jrsm.98.4.169]
- 39 Neary P, Kurli V, Nicholson A, MacDonald AW, Monson JR. Giant colonic diverticulum. *Ir J Med Sci* 2004; 173: 38-39 [PMID: 15732236]
- 40 **Hughes WL**, Greene RC. Solitary air cyst of peritoneal cavity. *AMA Arch Surg* 1953; **67**: 931-936 [PMID: 13103964 DOI: 10.1001/archsurg.1953.01260040944016]
- 41 Kricun R, Stasik JJ, Reither RD, Dex WJ. Giant colonic diverticulum. AJR Am J Roentgenol 1980; 135: 507-512 [PMID: 6773370 DOI: 10.2214/ajr.135.3.507]
- 42 Boijsen E. [Giant diverticulum of the sigmoid]. Fortschr Geb Rontgenstr Nuklearmed 1956; 84: 760-761 [PMID: 13344717 DOI: 10.1055/s-0029-1212924]
- 43 CASE RECORDS of the Massachusetts General Hospital; case 43402. *N Engl J Med* 1957; **257**: 677-680 [PMID: 13477370 DOI: 10.1056/NEJM195710032571410]
- 44 Frankenfeld RH, Waters CH, Schepeler TV. Giant air cyst of the abdomen; an unusual manifestation of diverticulitis of the sigmoid: report of a case. *Gastroenterology* 1959; 37: 103-106 [PMID: 13664009]
- 45 Melamed M, Pantone A. Giant diverticula of the colon. *Arch* Surg 1960; **81**: 723-725 [PMID: 13769150]
- 46 Macbeth WA, Riddle PR. Gas-Filled Abscess Cavity As A Manifestation Of Diverticulitis Of The Colon. Br J Radiol 1964; 37: 861-862 [PMID: 14256841 DOI: 10.1259/0007-1285-3 7-443-861]
- 47 Moore JM, Gold C. Giant Diverticulum Of Sigmoid Colon. Br J Surg 1964; 51: 876-878 [PMID: 14224957 DOI: 10.1002/ bjs.1800511122]
- 48 Bergeron RB, Hanley PH. Giant Sigmoid Diverticulum. Am J Surg 1965; 109: 660-662 [PMID: 14281895 DOI: 10.1016/ S0002-9610(65)80026-5]
- 49 Ferguson WH, Boinis GA. A giant diverticulum of the colon. Report of a case. *Med Ann Dist Columbia* 1966; 35: 66-68 [PMID: 5216609]
- 50 **Fontaine R**, Warter P, Bridier JJ, Philippe E. [Giant abdominal gas cyst in a patient with sigmoidal diverticulosis]. *J Radiol Electrol Med Nucl* 1966; **47**: 657-662 [PMID: 5974548]
- 51 **Beauchant J**, Debelut J, Payard J, Fontaine A, Breuil J. [Sigmoid cyst]. *Sem Hop* 1968; **44**: 1967-1968 [PMID: 4299972]
- 52 Finby N, Begg CF. Pneumocyst of colon. N Y State J Med 1968; 68: 2941-2943 [PMID: 5247024]
- 53 Piper JV, Thornley BA. Solitary giant diverticulum of the sigmoid colon. Br J Surg 1968; 55: 398-400 [PMID: 5648017 DOI: 10.1002/bjs.1800550515]
- 54 Vanapruks S, Fuhrman M. Giant solitary gas cyst of the sigmoid colon. A case report. *Radiology* 1969; 92: 1533-1534 [PMID: 5799844 DOI: 10.1148/92.7.1533]
- 55 Asch T, Milikow E, Gump F. Giant gas cyst of the sigmoid. Report of a case and review of the literature. *Radiology* 1970; 96: 409-410 [PMID: 5431429 DOI: 10.1148/96.2.409]
- 56 Barratt JG. Giant cyst of the sigmoid colon. Australas Radiol 1971; 15: 38-40 [PMID: 5103601 DOI: 10.1111/j.1440-1673.1971. tb01229.x]
- 57 Mainzer F, Minagi H. Giant sigmoid diverticulum. Am J Roentgenol Radium Ther Nucl Med 1971; 113: 352-354 [PMID: 5098639 DOI: 10.2214/ajr.113.2.352]
- 58 Swann JC, Giles KW. Giant diverticulum of the sigmoid

colon. *Br J Radiol* 1971; **44**: 551-553 [PMID: 5090715 DOI: 10.1259/0007-1285-44-523-551]

- 59 Saha SP, Roesch CB. A giant sigmoid diverticulum: report of a case. *Dis Colon Rectum* 1972; 15: 63-65 [PMID: 5058418 DOI: 10.1007/BF02587673]
- 60 Schenken JR, Cochran R. An intestinal-gas cyst, a rare complication of diverticulitis: report of a case. *Dis Colon Rectum* 1972; 15: 448-452 [PMID: 4645613 DOI: 10.1007/BF02642652]
- 61 Sibson DE, Edwards AJ. Giant gas-filled cyst of sigmoid colon. Report of a case and review of the literature. *Postgrad Med J* 1972; 48: 180-184 [PMID: 5024155 DOI: 10.1136/ pgmj.48.557.180]
- 62 Sagar S. Giant solitary diverticulum of the transverse colon with diverticulosis. *Br J Clin Pract* 1973; 27: 145-146 [PMID: 4761131]
- 63 **Joubaud F**, Plane P, Bouali AB, Ronceray J, Barthe JP. [Giant diverticulum of the colon]. *Sem Hop* 1974; **50**: 2536-2537 [PMID: 4376863]
- 64 **Kempczinski RF**, Ferrucci JT. Giant sigmoid diverticula: a review. *Ann Surg* 1974; **180**: 864-867 [PMID: 4433171 DOI: 10.1097/0000658-197412000-00012]
- 65 Rabinowitz JG, Farman J, Dallemand S, Twerskey J, Rosen Y. Giant sigmoid diverticulum. *Am J Roentgenol Radium Ther Nucl Med* 1974; 121: 338-343 [PMID: 4211051 DOI: 10.2214/ ajr.121.2.338]
- 66 **Smulewicz JJ**, Govoni AF. Giant air cysts of the colon. J Can Assoc Radiol 1974; **25**: 245-250 [PMID: 4424364]
- 67 **Sutorius DJ**, Bossert JE. Giant sigmoid diverticulum with perforation. *Am J Surg* 1974; **127**: 745-748 [PMID: 4832144 DOI: 10.1016/0002-9610(74)90362-6]
- 68 Barlow B, Goodhue WW, Schullinger JN. Giant congenital diverticulum of the sigmoid colon. J Pediatr Surg 1975; 10: 549-550 [PMID: 1151594 DOI: 10.1016/0022-3468(75)90204-3]
- 69 Harris RD, Anderson JE, Wolf EA. Giant air cyst of the sigmoid complicating diverticulitis: report of a case. *Dis Colon Rectum* 1975; 18: 418-424 [PMID: 1157646 DOI: 10.1007/BF02587437]
- 70 Moss AA. Giant sigmoid diverticulum: clinical and radiographic features. *Am J Dig Dis* 1975; 20: 676-683 [PMID: 1146791 DOI: 10.1007/BF01071176]
- 71 **Johns ER**, Hartley MG. Giant gas filled cysts of the sigmoid colon: a report of two cases. *Br J Radiol* 1976; **49**: 930-931 [PMID: 1009307 DOI: 10.1259/0007-1285-49-587-930]
- 72 Beal JM. Case report: giant diverticulum of sigmoid. *IMJ Ill* Med J 1977; **151**: 272-273 [PMID: 14911]
- 73 Camprodon R, Guerrero JA, Mendoza CG, Crespo C. Giant diverticula of the colon. *Br J Surg* 1977; 64: 628-629 [PMID: 588995 DOI: 10.1002/bjs.1800640905]
- 74 Foster DR, Ross B. Giant sigmoid diverticulum: clinical and radiological features. *Gut* 1977; 18: 1051-1053 [PMID: 606632 DOI: 10.1136/gut.18.12.1051]
- 75 **Macleod DA**, Jacques J. Solitary, paracolic gas cyst. *Md State Med J* 1977; **26**: 74-77 [PMID: 916744]
- 76 Ingram NP, Holford CP, Ellis WR. Two cases of giant intestinal gas cyst. Br J Surg 1978; 65: 214 [PMID: 638438 DOI: 10.1002/bjs.1800650321]
- 77 Wetrich RM, Sidhu DS. Giant sigmoid diverticulum. *West J Med* 1978; **128**: 539-541 [PMID: 664655]
- 78 Wetstein L, Camera A, Trillo RA, Zamora BO. Giant sigmoidal diverticulum: report of a case and review of the literature. *Dis Colon Rectum* 1978; 21: 110-112 [PMID: 648285 DOI: 10.1007/BF02586452]
- 79 Arianoff AA, Vielle C, Arianoff V, Nouzaradan J. [Giant diverticulum of the sigmoid]. Acta Chir Belg 1979; 78: 223-229 [PMID: 525163]
- 80 **Gallagher JJ**, Welch JP. Giant diverticular of the sigmoid colon: a review of differential diagnosis and operative management. *Arch Surg* 1979; **114**: 1079-1083 [PMID: 485842 DOI: 10.1001/archsurg.1979.01370330101020]
- 81 Teyssou H, Bureau M, Torras P, Ruiz R, Ter-Davtian M,

Tessier JP. [Giant diverticulum of the sigmoid: A report on one case and review of the literature (author's transl)]. *J Radiol* 1979; **60**: 439-443 [PMID: 501704]

- 82 Cameron CR. Giant sigmoid diverticulum. J R Coll Surg Edinb 1980; 25: 457-459 [PMID: 7230090]
- 83 Ona FV, Salamone RP, Mehnert PJ. Giant sigmoid diverticulitis. A cause of partial small bowel obstruction. Am J Gastroenterol 1980; 73: 350-352 [PMID: 7416132]
- 84 Slomic A, Saunders GM, Khor CY. [Giant diverticulum of the sigmoid]. J Can Assoc Radiol 1980; 31: 168-170 [PMID: 7419541]
- 85 Castagnone D, Ranzi T. Giant sigmoid diverticula. Case report and review. *Panminerva Med* 1981; 23: 203-206 [PMID: 7335372]
- 86 Cronin TG, Tway MS, Boraca CT. Recurrent giant air cyst of the colon. *IMJ Ill Med J* 1981; 160: 40-42 [PMID: 6114090]
- 87 Heimann T, Aufses AH. Giant sigmoid diverticula. Dis Colon Rectum 1981; 24: 468-470 [PMID: 7273985 DOI: 10.1007/ BF02626785]
- 88 Maresca L, Maresca C, Erickson E. Giant sigmoid diverticulum: report of a case. *Dis Colon Rectum* 1981; 24: 191-195 [PMID: 7227134 DOI: 10.1007/BF02962332]
- 89 Muhletaler CA, Berger JL, Robinette CL. Pathogenesis of giant colonic diverticula. *Gastrointest Radiol* 1981; 6: 217-222 [PMID: 7308693 DOI: 10.1007/BF01890252]
- 90 Rosenberg RF, Naidich JB. Plain film recognition of giant colonic diverticulum. *Am J Gastroenterol* 1981; 76: 59-69 [PMID: 7304543]
- 91 Wallers KJ. Giant diverticulum arising from the transverse colon of a patient with diverticulosis. *Br J Radiol* 1981; 54: 683-688 [PMID: 7260529 DOI: 10.1259/0007-1285-54-644-683]
- 92 **Pinsolle J**, Riviere J, Boisseau C, Videau J. [Giant diverticulum of the sigmoid colon. A rare complication of colonic diverticulosis. Review of the literature apropos of a case]. *J Chir* (Paris) 1982; **119**: 583-587 [PMID: 7174752]
- 93 Al-Jurf AS, Foucar E. Uncommon features of giant colonic diverticula. Dis Colon Rectum 1983; 26: 808-813 [PMID: 6641464 DOI: 10.1007/BF02554756]
- 94 Moesgaard J, Felding C. Giant diverticulum of the sigmoid colon. Acta Chir Scand 1983; 149: 445-447 [PMID: 6613485]
- 95 **Patel D**, Diab W. Giant colonic diverticulum. *N Y State J Med* 1983; **83**: 750-754 [PMID: 6575284]
- 96 Ricci MA, Cady D. Giant colonic diverticulum. N Y State J Med 1983; 83: 1153 [PMID: 6580559]
- 97 **Cullen GM**, Wepfer JF. Giant gas cysts of the sigmoid colon. *Wis Med J* 1984; **83**: 17-18 [PMID: 6711011]
- 98 van Vugt AB, Sleeboom C, Dekker LA, Mallens WM, ten Velde J. Giant cysts in diverticular disease of the sigmoid colon. *Neth J Surg* 1985; 37: 183-186 [PMID: 4088522]
- 99 Siskind BN, Burrell MI, Richter JO, Radin DR. CT appearance of giant sigmoid diverticulum. J Comput Assist Tomogr 1983; 10: 543-544 [PMID: 3700767]
- 100 Fields SI, Haskell L, Libson E. CT appearance of giant colonic diverticulum. *Gastrointest Radiol* 1987; 12: 71-72 [PMID: 3792763 DOI: 10.1007/BF01885106]
- 101 Smith TR, Tyler IM. CT demonstration of a giant colonic diverticulum. *Gastrointest Radiol* 1987; 12: 73-75 [PMID: 3792764 DOI: 10.1007/BF01885107]
- 102 Lapeyrie H, Balmes P, Loizon P, Delhoume JY. [Giant diverticulum of the transverse colon]. J Chir (Paris) 1988; 125: 717-720 [PMID: 3068239]
- 103 Maréchal A, Brousse P, Rousseau J. [Giant diverticulum of the colon. Apropos of 2 cases]. J Radiol 1989; 70: 43-46 [PMID: 2715967]
- 104 van Niekerk AJ, Fourie PA. Giant colonic diverticulum--a radiological diagnostic problem. A case report. S Afr Med J 1989; 75: 447-448 [PMID: 2718074]
- 105 Scerpella PR, Bodensteiner JA. Giant sigmoid diverticula. Report of two cases. *Arch Surg* 1989; **124**: 1244-1246 [PMID: 2802990 DOI: 10.1001/archsurg.1989.01410100150027]

- 106 Fontanelle L, Le Goff JY, Convard JP. [Giant diverticulum of the colon. Apropos of a case disclosed by complication]. Ann Radiol (Paris) 1991; 34: 398-400 [PMID: 1822663]
- 107 Ritchie AJ, Carson JG, Humphreys WG. Encysted pneumatocele: a complication of diverticular disease. Br J Surg 1991; 78: 683 [PMID: 2070233 DOI: 10.1002/bjs.1800780615]
- 108 Agarwal DK, Choudhuri G, Dhiman RK, Kapoor VK. Giant colonic diverticulae presenting as painless abdominal lump. *Indian J Gastroenterol* 1992; **11**: 90 [PMID: 1428041]
- 109 Levi DM, Levi JU, Rogers AI, Bergau DK, Wenger J. Giant colonic diverticulum: an unusual manifestation of a common disease. Am J Gastroenterol 1993; 88: 139-142 [PMID: 8420256]
- 110 Slawson SH, Sykes MW, Binkovitz LA. Giant pseudodiverticulum of the sigmoid colon. *Mayo Clin Proc* 1993; 68: 707-708 [PMID: 8350645 DOI: 10.1016/S0025-6196(12)60609-0]
- 111 Nagler-Reus M, Guhl L, Arlart IP. [Giant diverticulum of the sigmoid colon]. *Rofo* 1994; 161: 171-173 [PMID: 8054553 DOI: 10.1055/s-2008-1032514]
- 112 Case records of the Massachusetts General Hospital. Weekly clinicopathological exercises. Case 19-1994. A 47-year-old woman with long-standing intermittent abdominal pain, vomiting, and marked weight loss. *N Engl J Med* 1994; **330**: 1376-1381 [PMID: 8152451]
- 113 Naber A, Sliutz AM, Freitas H. Giant diverticulum of the sigmoid colon. *Br J Surg* 1995; 82: 985 [PMID: 7648126 DOI: 10.1002/bjs.1800820740]
- 114 Naber A, Sliutz AM, Freitas H. Giant diverticulum of the sigmoid colon. Int J Colorectal Dis 1995; 10: 169-172 [PMID: 7561437 DOI: 10.1007/BF00298542]
- 115 Nano M, De Simone M, Lanfranco G, Bronda M, Lale-Murix E, Aimonino N, Anselmetti GC. Giant sigmoid diverticulum. *Panminerva Med* 1995; 37: 44-48 [PMID: 7478721]
- 116 Ueda P, Hall D. Images in clinical medicine. Giant colonic diverticulum. *N Engl J Med* 1995; **333**: 228 [PMID: 7791839 DOI: 10.1056/NEJM199507273330405]
- 117 **D'Almeida MJ**, McQuiston JH. Giant sigmoid diverticulum. J Am Osteopath Assoc 1996; **96**: 309-313 [PMID: 8936449]
- 118 Mehta DC, Baum JA, Dave PB, Gumaste VV. Giant sigmoid diverticulum: report of two cases and endoscopic recognition. *Am J Gastroenterol* 1996; **91**: 1269-1271 [PMID: 8651191]
- 119 Roger T, Rommens J, Bailly J, Vollont GH, Belva P, Delcour C. Giant colonic diverticulum: presentation of one case and review of the literature. *Abdom Imaging* 1996; 21: 530-533 [PMID: 8875878 DOI: 10.1007/s002619900120]
- 120 Grover H, Nair S, Hertan H. Giant true diverticulum of sigmoid colon. Am J Gastroenterol 1998; 93: 2267-2268 [PMID: 9820412 DOI: 10.1111/j.1572-0241.1998.00631.x]
- 121 Kuganeswaran E, Fisher JK. Giant sigmoid diverticulum: a rare manifestation of diverticular disease. *South Med J* 1998; 91: 952-955 [PMID: 9786292 DOI: 10.1097/00007611-19981000 0-00011]
- 122 Custer TJ, Blevins DV, Vara TM. Giant colonic diverticulum: a rare manifestation of a common disease. J Gastrointest Surg 1999; 3: 543-548 [PMID: 10482713 DOI: 10.1016/S1091-255X(99)80110-3]
- 123 Díaz Candamio MJ, Pombo F, Yebra MT. Amyloidosis presenting as a perforated giant colonic diverticulum. *Eur Radiol* 1999; 9: 715-718 [PMID: 10354891 DOI: 10.1007/ s003300050739]
- 124 Havenstrite KA, Harris JA, Rivera DE. Giant colonic diverticulum: report of a case. Am Surg 1999; 65: 578-580 [PMID: 10366213]
- 125 Naing T, Ray S, Loughran CF. Giant sigmoid diverticulum: a report of three cases. *Clin Radiol* 1999; 54: 179-181 [PMID: 10201868 DOI: 10.1016/S0009-9260(99)91011-5]
- 126 Roth T, Demartines N, Gavelli A, Huguet C. [Giant diverticula of the colon. Apropos of 2 cases]. *Chirurgie* 1999; **124**: 307-312 [PMID: 10429306 DOI: 10.1016/S0001-4001(99)80098-1]
- 127 Arima N, Tanimoto A, Hamada T, Sasaguri Y, Sasaki E, Shimokobe T. MALT lymphoma arising in giant diverticulum

Nigri G et al. Giant colonic diverticulum

of ascending colon. *Am J Gastroenterol* 2000; **95**: 3673-3674 [PMID: 11151934 DOI: 10.1111/j.1572-0241.2000.03414.x]

- 128 Brouland JP, Poupard B, Nemeth J, Valleur P. Lipomatous polyposis of the colon with multiple lipomas of peritoneal folds and giant diverticulosis: report of a case. *Dis Colon Rectum* 2000; 43: 1767-1769 [PMID: 11156466 DOI: 10.1007/ BF02236867]
- 129 Philip J, Whittlestone TH, Hamilton SG. An unusual case of acute urinary retention. *BJU Int* 2000; **85**: 557–554
- 130 Rosen NG, Gibbs DL, Soffer SZ, Valderrama E, Lee TK. Uroepithelium in a colonic diverticulum. *J Pediatr Surg* 2000; 35: 1375-1376 [PMID: 10999705 DOI: 10.1053/jpsu.2000.9342]
- 131 Steenvoorde P, Tollenaar RA. Gastrointestinal: giant inflammatory colonic diverticulum. J Gastroenterol Hepatol 2002; 17: 805 [PMID: 12121512 DOI: 10.1046/j.1440-1746.2002.02847.x]
- 132 Silberman EL, Thorner MC. Volvulus of giant sigmoidal diverticulum. JAMA 1961; 177: 782-784 [DOI: 10.1001/jama.1 961.73040370014014]
- 133 Elfrink RJ, Miedema BW. Colonic diverticula. When complications require surgery and when they don't. *Postgrad*

Med 1992; 92: 97-98, 101-102, 105, 108 passim [PMID: 1332012]

- 134 **Bonvin MMP**, Bonte G. Diverticules géants du sigmoide. *Arch Mal Dig Mal Nutr* 1946; **35**: 353–355
- 135 Casas DJ, Tenesa M, Alastrué A, Hidalgo F, Barranco LC, Olazabal A. Case report: uncommon radiological and pathological features of giant colonic diverticula. *Clin Radiol* 1991; 44: 125-127 [PMID: 1884582 DOI: 10.1016/ S0009-9260(05)80513-6]
- 136 Silen W, Sheiman RG. Giant colonic diverticulum. N Engl J Med 1995; 333: 1645 [PMID: 7477214 DOI: 10.1056/ NEJM199512143332418]
- 137 Painter NS, Burkitt DP. Diverticular disease of the colon: a deficiency disease of Western civilization. Br Med J 1971; 2: 450-454 [PMID: 4930390 DOI: 10.1136/bmj.2.5759.450]
- 138 Gooszen AW, Gooszen HG, Veerman W, Van Dongen VM, Hermans J, Klien Kranenbarg E, Tollenaar RA. Operative treatment of acute complications of diverticular disease: primary or secondary anastomosis after sigmoid resection. *Eur J Surg* 2001; 167: 35-39 [PMID: 11213818 DOI: 10.1080/11 0241501750069792]
 - P- Reviewer: Cologne KG, Lorenzo-Zuniga V, Perakath B, Stanghellini V, Steele SR S- Editor: Ma YJ L- Editor: A E- Editor: Wang CH







Published by Baishideng Publishing Group Inc

8226 Regency Drive, Pleasanton, CA 94588, USA Telephone: +1-925-223-8242 Fax: +1-925-223-8243 E-mail: bpgoffice@wjgnet.com Help Desk: http://www.wjgnet.com/esps/helpdesk.aspx http://www.wjgnet.com





© 2015 Baishideng Publishing Group Inc. All rights reserved.