# LETTER TO THE EDITOR

# A Case of 18p Chromosomal Deletion Encompassing GNAL in a Patient With Dystonia-Parkinsonism

Giulia Di Rauso.<sup>1,2,3</sup> Francesco Cavallieri,<sup>3</sup><sup>™</sup> Edoardo Monfrini,<sup>4,5</sup> Alessandro Fraternali.<sup>6</sup> Valentina Fioravanti,<sup>3</sup> Sara Grisanti,<sup>7</sup> Annalisa Gessani,<sup>2</sup> Isabella Campanini,<sup>8</sup> Andrea Merlo,<sup>8</sup> Giulia Toschi,<sup>3</sup> Manuela Napoli,<sup>9</sup> Rosario Pascarella,<sup>9</sup> Rosamaria Silipigni,<sup>10</sup> Palma Finelli,<sup>10,11</sup> Jefri J. Paul,<sup>12</sup> Peter Bauer,<sup>12</sup> Annibale Versari,<sup>6</sup> Alessio Di Fonzo,<sup>5</sup> Franco Valzania<sup>3</sup>

<sup>1</sup>Department of Biomedical, Metabolic and Neural Sciences, University of Modena and Reggio Emilia, Modena, Italy

<sup>2</sup>Neurology, Neuroscience Head Neck Department, Azienda Ospedaliero-Universitaria di Modena, Modena, Italy

<sup>3</sup>Neurology Unit, Neuromotor & Rehabilitation Department, Azienda USL-IRCCS di Reggio Emilia, Reggio Emilia, Italy

<sup>4</sup>Fondazione IRCCS Ca' Granda Ospedale Maggiore Policlinico, Neurology Unit, Milan, Italy

<sup>5</sup>Dino Ferrari Center, Neuroscience Section, Department of Pathophysiology and Transplantation, University of Milan, Milan, Italy

<sup>6</sup>Nuclear Medicine Unit, Azienda Unità Sanitaria Locale-IRCCS of Reggio Emilia, Reggio Emilia, Italy

<sup>7</sup>Clinical and Experimental Medicine PhD Program, University of Modena and Reggio Emilia, Modena, Italy

<sup>8</sup>LAM-Motion Analysis Laboratory, Neuromotor and Rehabilitation Department, AUSL-IRCCS Reggio Emilia, Reggio Emilia, Italy

<sup>9</sup>Neuroradiology Unit, Radiology Department, Azienda USL-IRCCS di Reggio Emilia, Reggio Emilia, Italy

<sup>10</sup>Medical Genetics Laboratory, Fondazione IRCCS Ca' Granda Ospedale Maggiore Policlinico, Milan, Italy

<sup>11</sup>Department of Medical Biotechnology and Translational Medicine, University of Milan, Segrate, Milan, Italy

<sup>12</sup>CENTOGENE GmbH, Rostock, Germany

Dear Editor.

Deletions of the short arm of chromosome 18 encompassing the GNAL gene are associated with 18p deletion syndrome; the clinical features of this syndrome include facial dysmorphism, short stature, mental retardation, and movement disorders, particularly dystonia.1 Heterozygous loss-of-function variants of GNAL are known to cause adult-onset cranio-cervical dystonia and/or asymmetric dystonic tremor.<sup>2</sup> GNAL-related dystonia (DYT-GNAL) exhibits an autosomal dominant (AD) inheritance pattern with incomplete penetrance and variable phenotypic expressivity. A limited number of cases of DYT-GNAL have been reported thus far; therefore, its clinical spectrum has yet to be fully explored.<sup>2</sup> In this case report, we describe a patient with dystonia-parkinsonism and evidence of nigrostriatal denervation carrying a chromosome 18p deletion encompassing the entire GNAL gene.

gidity of the right side of the body with abnormal posture of the right upper limb, which appeared simultaneously a few months previously. Neurological examination revealed rightsided hemiparkinsonism with concomitant marked dystonic posture of the right upper limb, right lower limb dystonia with slight eversion of the foot, forward trunk flexion, hypomimia and reduced right arm swing during gait (Supplementary Video 1 in the online-only Data Supplement). His past medical history was unremarkable; in particular, no history of a decreased sense of smell, depression or psychiatric disorders, autonomic dysfunction, sleep disturbances, or gastrointestinal symptoms was reported. There was no family history of Parkinson's disease (PD) or other movement disorders. Brain magnetic resonance imaging did not reveal any significant alterations (Figure 1A), while ioflupane [123I] SPECT imaging revealed a moderate reduction in presynaptic dopaminergic uptake in the left caudate nucleus and bilateral putamen (Figure 1B). [<sup>18</sup>F] Fluoro-

A 55-year-old man reported slowness of movement and ri-

🖾 Corresponding author: Francesco Cavallieri, MD, PhD Neurology Unit, Neuromotor & Rehabilitation Department, Azienda USL-IRCCS di Reggio Emilia, Viale Risorgimento 80, Reggio Emilia 42123, Italy / Tel: +39-0522-295565 / E-mail: francesco.cavallieri@ausl.re.it

© This is an Open Access article distributed under the terms of the Creative Commons Attribution Non-Commercial License (https://creativecommons.org/ icenses/by-nc/4.0) which permits unrestricted non-commercial use, distribution, and reproduction in any medium, provided the original work is properly cited.

dopa PET confirmed nigrostriatal degeneration, as evidenced by reduced uptake in both putamina, which was more apparent on the left side (Figure 1C). Treatment with levodopa/ benserazide (100 mg three times a day) was started and had a subjective benefit on motor symptoms (i.e., rigidity, bradykinesia and gait). An acute levodopa challenge was administered, which slightly improved the Unified Parkinson's Disease Rating Scale (UPDRS-III) motor subscore, particularly for items evaluating rigidity (namely, neck, right upper and lower extremities, and left upper and lower extremities) (off-med UPDRS = 25 points vs. on-med UPDRS = 19 points; improvement of 24%). Conversely, dystonia did not improve after levodopa administration. Moreover, evaluations of blood pressure and heart rate in patient with clinostatism and orthostatism (at the first and third minutes) in both the off- and on-med states did not reveal changes consistent with orthostatic hypotension. Perceptual-acoustic speech analysis was performed with the free beta version of Dysarthria Analyzer software in both the off-med and on-med conditions<sup>3</sup> and revealed a dysarthric pattern characterized by disfluencies, hypoarticulation of consonants and consonant clusters and excessive vowel prolongation, which did not change significantly after levodopa intake. Gait instrumental analysis4 without

medication (off-med condition) revealed a spontaneous walking speed of 53% height/second (h/s) further reduced to 40% h/s during fast walking because of increased rigidity. After levodopa intake (on-med condition), at the request for fast walking, the patient's speed successfully increased to 72% h/s. Neuropsychological assessment revealed slight deficits in critical thinking, short-term verbal memory and bradyphrenia. The absence of nonmotor PD symptoms, the suboptimal response to levodopa and the disproportionate presence of dystonia prompted clinicians to consider alternative diagnoses to idiopathic PD and to perform genetic analyses within the Rostock International Parkinson Disease (ROPAD) study.5 Genetic testing for PD and dystonia through an NGS gene panel<sup>5</sup> was performed, revealing a heterozygous 1.3 Mb genomic deletion, including the GNAL gene (NM 182978: exons 1-12). Array-CGH analysis confirmed the presence of a large chromosome 18 deletion (hg19, chr18: 10633666-11904117) involving four genes: PIEZO2, GNAL, CHMP1B, and MPPE1 (Figure 1D, E). None of these genes, except for GNAL, are known to cause AD disease when deleted.

We reported a case of adult-onset dystonia-parkinsonism with nigrostriatal denervation in a patient carrying a chromosome 18p deletion encompassing *GNAL*. To our knowledge, degenera-

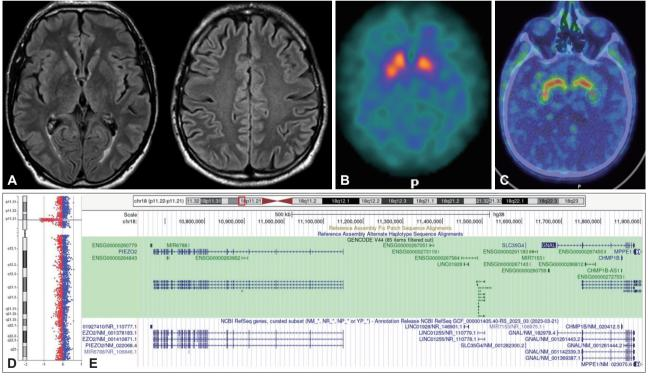

**Figure 1.** Brain MRI, dopaminergic imaging and description of genetic findings. A: Brain MRI did not show any significant alterations. B: loflupane [<sup>123</sup>]] SPECT imaging revealed a moderate reduction in presynaptic dopaminergic uptake in the left caudate nucleus and bilateral putamen. C: [<sup>19</sup>F] Fluorodopa PET confirmed nigrostriatal degeneration, showing reduced uptake in both putamina, which was more apparent on the left side. D: Graphical representation of the array-CGH results revealing the chromosome 18 deletion (hg19, chr18:10633666-11904117). E: Snapshot of the deleted region on chromosome 18 using the UCSC genome browser (www.genome.ucsc.edu). In addition to complete deleted. MRI, magnetic resonance imaging; SPECT, single-photon emission computed tomography; PET, positron emission tomography.



tive parkinsonism has never been reported as a clinical manifestation of 18p deletion syndrome. Considering that no candidate PD risk genes (such as NDUFV2<sup>6</sup>) were included in the deletion and that none of the deleted genes, except for GNAL, are known to cause AD diseases when deleted, we speculated that GNAL could play a significant role not only in dystonia but also in parkinsonism. GNAL encodes the alpha subunit of the heterotrimeric guanine nucleotide-binding protein [Ga(olf)]. Ga(olf)is particularly enriched in striatal medium spiny neurons and couples dopamine type 1 receptors in the direct pathway and adenosine A2A receptors in the indirect pathway for activation of adenvlate cyclase type 5. Therefore,  $G\alpha(olf)$  plays a key role in signal transduction within the basal ganglia.<sup>2</sup> Interestingly, Ga(olf) was found to be expressed in the dopaminergic neurons of the substantia nigra in rats and was reported to be downregulated in the postmortem brains of PD patients.7 These preliminary observations provide a possible pathogenetic link between GNAL impairment and dopaminergic dysfunction. This unusual case may expand the clinical and pathological features associated with GNAL mutations to include dystonia-parkinsonism and dopaminergic denervation. However, a casual rather than causal co-occurrence of PD and dystonia in our patient cannot be excluded at present, and additional evidence is needed to link parkinsonism with 18p deletions. In conclusion, we described a case of dystonia-parkinsonism with nigrostriatal denervation carrying a chromosome 18p deletion encompassing GNAL, prompting further investigation of the possible link between this gene and adult-onset dystonia-parkinsonism.

# **Ethics Statement**

The authors confirm that the approval of an institutional review board was not required for this work. Written informed consent was obtained from the patient to be videoed for publication.

### Supplementary Video Legends

Video 1. Neurological examination revealed right-sided hemiparkinsonism with concomitant marked dystonic posture of the right upper limb, right lower limb dystonia with slight eversion of the foot, forward trunk flexion, hypomimia and reduced right arm swing during walking. The video was recorded before levodopa administration.

# Supplementary Materials

The online-only Data Supplement is available with this article at https://doi.org/10.14802/jmd.23222.

# **Conflicts of Interest**

The authors have no financial conflicts of interest.

#### **Funding Statement**

This study was partially supported by Italian Ministry of Health – Ricerca Corrente Annual Program 2023.

# Acknowledgments

None

#### **Author Contributions**

Conceptualization: Giulia Di Rauso, Francesco Cavallieri, Franco Valzania. Data curation: all authors. Investigation: all authors. Supervision: Alessio Di Fonzo, Franco Valzania. Writing—original draft: Giulia Di Rauso, Francesco Cavallieri, Franco Valzania. Writing—review & editing: all authors.

#### ORCID iDs

Giulia Di Rauso Francesco Cavallieri Edoardo Monfrini Isabella Campanini Andrea Merlo Manuela Napoli Rosario Pascarella Peter Bauer Alessio Di Fonzo Franco Valzania https://orcid.org/0000-0001-7159-9311 https://orcid.org/0000-0001-5836-1982 https://orcid.org/0000-0003-4720-9234 https://orcid.org/0000-0002-9286-6711 https://orcid.org/0000-0002-0587-5686 https://orcid.org/0000-0002-0512-9298 https://orcid.org/0000-0001-9414-4555 https://orcid.org/0000-0001-6478-026X https://orcid.org/0000-0003-4887-1692

# REFERENCES

- Crosiers D, Blaumeiser B, Van Goethem G. Spectrum of movement disorders in 18p deletion syndrome. Mov Disord Clin Pract 2019;6:70-73.
- Carecchio M, Panteghini C, Reale C, Barzaghi C, Monti V, Romito L, et al. Novel GNAL mutation with intra-familial clinical heterogeneity: expanding the phenotype. Parkinsonism Relat Disord 2016;23:66-71.
- Hlavnička J, Růžičková H, Tykalová T, Novotny M, Rusz J. Dysarthria analyzer. Beta version (computer program) [Internet]. Strakonice: Dysarthria analyzer, 2022 [accessed on 2023 Apr 20]. Available at: http://www. dysan.cz/.
- 4. Cavallieri F, Campanini I, Gessani A, Budriesi C, Fioravanti V, Di Rauso G, et al. Long-term effects of bilateral subthalamic nucleus deep brain stimulation on gait disorders in Parkinson's disease: a clinical-instrumental study. J Neurol 2023;270:4342-4353.
- Skrahina V, Gaber H, Vollstedt EJ, Förster TM, Usnich T, Curado F, et al. The Rostock International Parkinson's Disease (ROPAD) study: protocol and initial findings. Mov Disord 2021;36:1005-1010.
- Esposito F, Addor MC, Humm AM, Vingerhoets F, Wider C. GNAL deletion as a probable cause of dystonia in a patient with the 18p- syndrome. Parkinsonism Relat Disord 2014;20:351-352.
- Grison A, Zucchelli S, Urzi A, Zamparo I, Lazarevic D, Pascarella G, et al. Mesencephalic dopaminergic neurons express a repertoire of olfactory receptors and respond to odorant-like molecules. BMC Genomics 2014; 15:729.